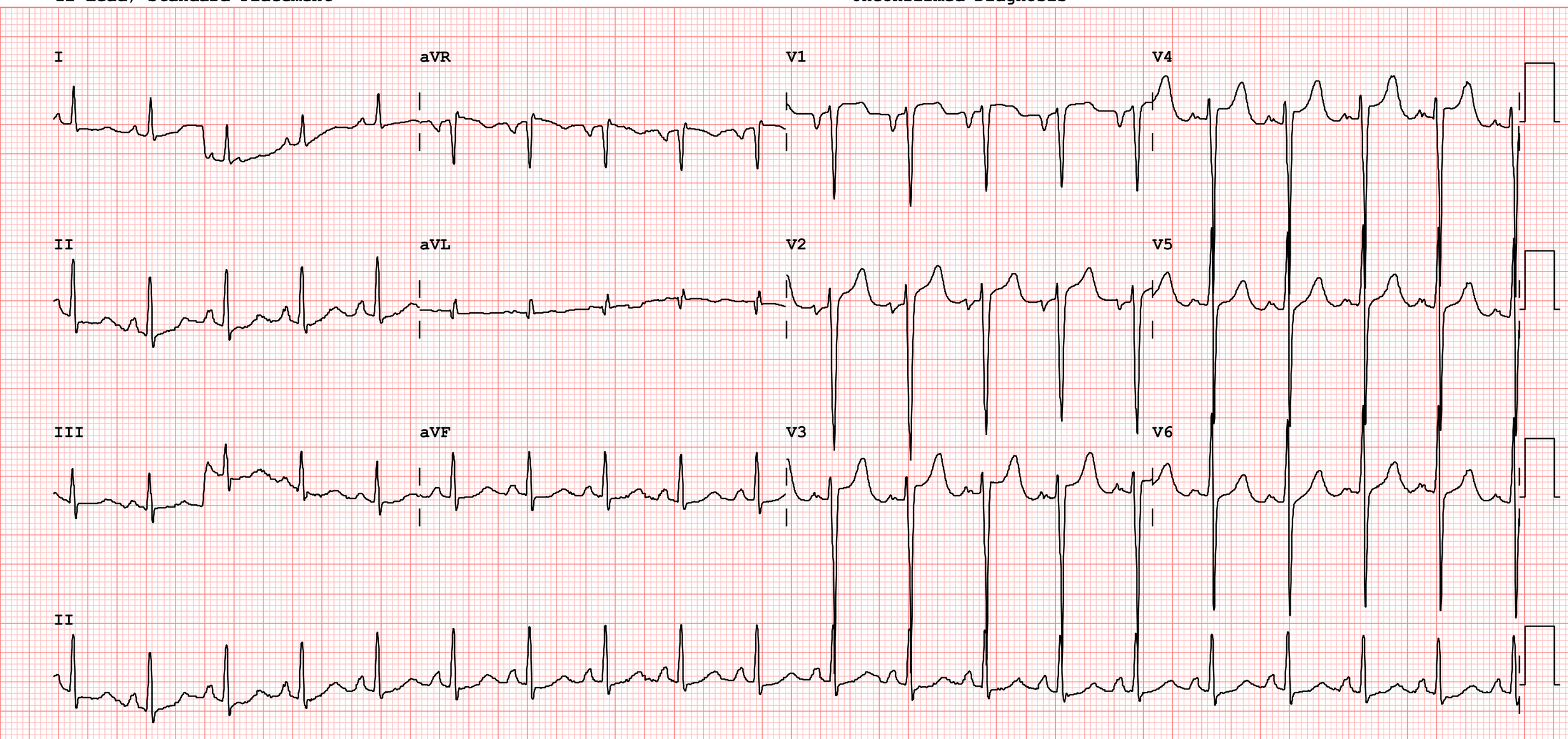
THIRUMALAREDDY BALREDDY 29/11/2021 10:29:24

51 Years Male SRINIVASA HEART CENTRE,HNK,WGL.

Rate	116	. SINUS TACHYCARDIA	rate> 99
RR	517	. LAE, CONSIDER BIATRIAL ENLARGEMENT	P>80mS <-.15mV V1&>.25mV limb lds
PR	143	. ABNORMAL R-WAVE PROGRESSION, LATE TRANSITION	QRS area<0 in V5/V6
QRSD	80	. LEFT VENTRICULAR HYPERTROPHY	multiple voltage criteria
QT	350	. ST ELEV, PROBABLE NORMAL EARLY REPOL PATTERN	ST elevation, age<55
QTcB	487	. BORDERLINE PROLONGED QT INTERVAL	QTc >475mS
QTcF	436		
--AXIS--			
P	62		
QRS	59		
T	80		

- ABNORMAL ECG -

12 Lead; Standard Placement Unconfirmed Diagnosis



Device: Speed: 25 mm/sec Limb: 10 mm/mV Chest: 10.0 mm/mV F 60~ 0.15-150 Hz 100B CL P?